

DENTITION.

INCISOR.  
CANINE.  
PREMOLAR.  
MOLAR.

ZYGOMATIC ARCH.  
FORAMEN MAGNUM.  
ASCENDING RAMUS OF MANDIBLE.  
TEMPORAL MUSCLE.  
MASSETER MUSCLE

CHIMPANZEE.

AUSTRALOPTHECUS.

HUMAN.

Underside  
of skull



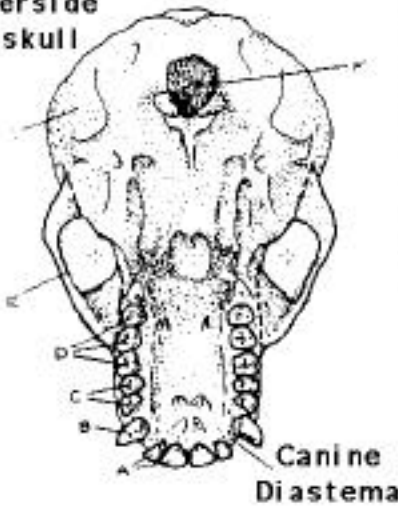

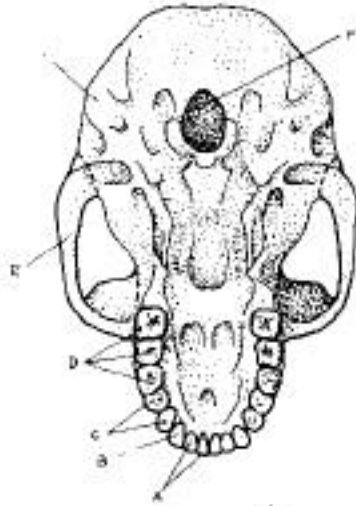

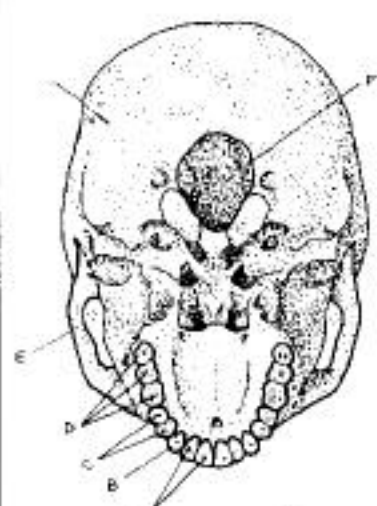

Lower  
Jaw

